# ORIGINAL ARTICLE

Iannis E. Adamopoulos · Lynett Danks · Ichiro Itonaga · Rachel M. Locklin · Afsie Sabokbar · David J. P. Ferguson · Nicholas A. Athanasou

# Stimulation of osteoclast formation by inflammatory synovial fluid

Received: 15 September 2005 / Accepted: 8 March 2006 / Published online: 21 April 2006 © Springer-Verlag 2006

Abstract Peri-articular bone resorption is a feature of arthritis due to crystal deposition and rheumatoid disease. Under these conditions, the synovial fluid contains numerous inflammatory cells that produce cytokines and growth factors which promote osteoclast formation. The aim of this study was to determine whether inflammatory synovial fluid stimulates the formation of osteoclasts. Synovial fluid from rheumatoid arthritis (RA), pyrophosphate arthropathy (PPA) and osteoarthritis (OA) patients was added to cultures (n=8) of human peripheral blood mononuclear cells (PBMCs) in the presence and absence of macrophage colony-stimulating factor (M-CSF) and the receptor activator of NF-KB ligand (RANKL). Osteoclast formation was assessed by the formation of cells positive for tartrate-resistant acid phosphatase (TRAP) and vitronectin receptor (VNR) and the extent of lacunar resorption. The addition of 10% OA, RA and PPA synovial fluid to PBMC cultures resulted in the formation of numerous multinucleated or mononuclear TRAP<sup>+</sup> and VNR<sup>+</sup> cells which were capable of lacunar resorption. In contrast to

I. E. Adamopoulos · L. Danks · R. M. Locklin · A. Sabokbar Institute of Musculoskeletal Sciences, Botnar Research Centre, University of Oxford, Oxford, UK

I. Itonaga Department of Orthopaedic Surgery, Oita Medical University, 1-1 Idaigaoka, Hasama-machi, Oita-gun, Oita 879-5593, Japan

D. J. P. Ferguson Nuffield Department of Clinical Laboratory Science, John Radcliffe Hospital, Oxford, UK

I. E. Adamopoulos · N. A. Athanasou (⊠) Department of Pathology, Nuffield Orthopaedic Centre, Windmill Road, Headington, Oxford, OX3 7LD, UK e-mail: nick.athanasou@ndos.ox.ac.uk Tel.: +44-1865-227619 Fax: +44-1865-227354 PBMC cultures incubated with OA synovial fluid, there was marked stimulation of osteoclast formation and resorption in cultures containing inflammatory RA and PPA synovial fluid which contained high levels of tumour necrosis factor alpha, a factor which is known to stimulate RANKL-induced osteoclast formation.

**Keywords** Synovial fluid · Rheumatoid arthritis · Crystal · Pyrophosphate · Osteoclast

#### Introduction

Bone resorption is a common feature of a number of inflammatory joint conditions including rheumatoid arthritis (RA) and crystal (e.g. urate, pyrophosphate) arthropathy. In both RA and acute crystal arthritis, the synovial fluid is characterised as inflammatory; it contains abundant neutrophil polymorphs and other leucocytes, including macrophages and lymphocytes [12, 29]. These activated inflammatory cells produce abundant cytokines and growth factors as well as proteolytic enzymes and immune components that are known to promote osteoclastic bone resorption [11].

Osteoclasts are multinucleated cells which are specialised to carry out lacunar bone resorption [4]. Osteoclasts are formed by the fusion of mononuclear osteoclast precursors that are found in the bone marrow and the monocyte fraction of peripheral blood; osteoclasts can also be formed from tissue macrophages, including synovial macrophages [13, 14]. Osteoclast formation occurs in the presence of macrophage colony-stimulating factor (M-CSF) and receptor activator of nuclear factor  $\kappa$  beta ligand (RANKL), a tumour necrosis factor (TNF)-related protein [26, 33]. RANKL is expressed on the membrane of osteoblasts, some fibroblasts (e.g. synovial fibroblasts) and inflammatory cell (e.g. T lymphocyte) populations, and is released locally as a soluble factor [16]. Osteoclastogenesis involves binding of RANKL to the receptor activator of NF- $\kappa$ B (RANK), which is present on osteoclast precursors. This process is inhibited by osteoprotegerin (OPG), a

soluble decoy receptor for RANK, which is produced by many cells, including osteoblasts, synovial fibroblasts and T lymphocytes [16, 37, 40].

The concentration of inflammatory cytokines, such as TNF $\alpha$  and interleukin (IL)-1, is elevated in the synovial fluid of various forms of inflammatory arthritis [28, 32]. This is of interest because it has recently been shown that inflammatory cytokines can influence the expression of RANKL and OPG by bone stromal cells [15, 16]; this cytokine effect could account for the recent observation that the soluble RANKL to OPG ratio is increased in the synovial fluid of patients with RA compared with those with OA [22]. The increase in inflammatory cytokines found in various forms of inflammatory and non-inflammatory arthritis may also directly contribute to osteoclast formation and bone resorption under these conditions because it has recently been shown that cytokine factors, such as TNF $\alpha$ , IL-6 and IL-11, are capable of inducing osteoclast differentiation (in the presence of M-CSF) by a RANKL-independent mechanism [8, 21, 24, 25].

In this study, we have sought to determine the effect of inflammatory and non-inflammatory synovial fluid on osteoclast formation and lacunar resorption. We have analysed the effect of synovial fluid taken from uninflamed OA joints and compared it with that of inflammatory synovial fluid taken from joints affected by RA and crystal (pyrophosphate) arthritis on monocyte–osteoclast differentiation. Our findings indicate that inflammatory synovial fluid is capable of stimulating osteoclast formation and that, in this way, it may contribute to the joint destruction that occurs under these conditions.

# **Materials and methods**

#### Reagents

All cell incubations were performed in alpha minimal essential medium ( $\alpha$ MEM) (Gibco, UK) supplemented with glutamine (2 mM), benzyl penicillin (100 IU/ml) and streptomycin (10 µg/ml). Positive control cultures were supplemented with 10% foetal bovine serum (FBS). Test cultures were supplemented with 10% RA, pyrophosphate arthritis (PPA) or OA synovial fluid. Cell cultures were incubated at 37°C in a humidified atmosphere with 5% CO<sub>2</sub>. Hyaluronidase was purchased from Sigma-Aldrich (UK). Amgen Inc. (Thousand Oaks, CA, USA) kindly provided the soluble RANKL. Human M-CSF was purchased from R&D Systems (UK).

Preparation of synovial fluid

Synovial fluid was aspirated from the hip and knee joints of five seropositive RA patients (five women; average age, 49.3 years), six OA patients (four women and two men; average age, 67.7 years) and three PPA patients (one woman and two men; average age, 66.6 years). The patient diagnoses of OA, RA and PPA were made on the basis of

clinical, radiological and relevant serological examination as well as histology of the synovial tissues (Fig. 1) [2]. Using the grading system of Krenn et al. [23] for the degree of synovitis, the inflammatory changes in the joints examined ranged from 0 to 1 in OA, 2 to 3 in RA and 1 to 3 in PPA. Each synovial fluid was defined as inflammatory or non-inflammatory on the basis of the white blood cell count per cubic millimetre (WBC/mm<sup>3</sup>) as previously described [12, 29]; non-inflammatory synovial fluids contained less than 1,500 WBC/mm<sup>3</sup>, and inflammatory synovial fluids contained more than 1,500 WBC/ mm<sup>3</sup>. The presence of typical, positively birefringent crystals in PPA synovial fluid samples was confirmed by polarization microscopy. A sample of each fluid was also sent for microbiological culture to confirm the absence of infection. Each synovial fluid sample was incubated with hyaluronidase (1,000 U/ml) at 37°C for 45 min and then centrifuged at  $700 \times g$  for 10 min to remove all cells.

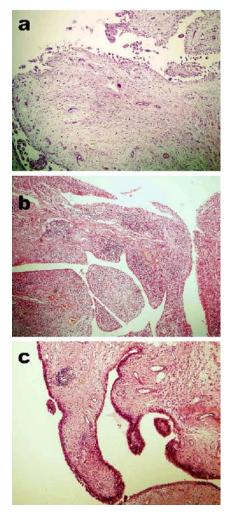

Fig. 1 Representative histology of **a** OA, **b** RA and **c** PPA synovium of joints from which synovial fluid was obtained. In RA and PPA synovium, there is, respectively, a diffuse and focal chronic inflammatory cell infiltrate. Haematoxylin and eosin, original magnification  $\times 40$ 

Aliquots of the synovial fluid were then placed in vials and stored at  $-80^{\circ}$ C.

Isolation and culture of human monocytes

The peripheral blood of eight healthy male donors (age 25-40) was collected into tubes containing EDTA, diluted 1:1 in  $\alpha$ MEM, layered over Ficoll-Hypaque (Pharmacia, UK) and centrifuged at  $693 \times g$  for 18 min at 4°C. The peripheral blood mononuclear cell (PBMC) layer was removed and washed in  $\alpha$ MEM, and the cell pellet was then resuspended in  $\alpha$ MEM/FBS. The number of PBMCs in the cell suspension was counted in a haemocytometer after lysis of red cells with a 5% v/v acetic acid solution. PBMCs  $(2 \times 10^5)$  were added to 4-mm-diameter dentine slices and 6-mm-diameter glass cover-slips and incubated for 2 h at 37°C in 5% CO<sub>2</sub>. After 2 h of incubation, nonadherent cells were then removed by vigorous washing. Dentine slices and glass cover-slips were then transferred to 16-mm-diameter wells of a 24-well tissue culture plate and incubated for up to 21 days in  $\alpha$ MEM supplemented with 10% RA, PPA or OA synovial fluid in the presence and absence of human M-CSF (25 ng/ml) and RANKL (30 ng/ml). Positive controls consisted of PBMCs cultured in the presence of 10% FBS with M-CSF (25 ng/ml) and RANKL (30 ng/ml). The culture medium and respective supplements were entirely replaced every 3 days.

Analysis of CD44 receptor expression on human PBMCs by flow cytometry

Cells were washed once in 1 ml wash buffer (PBS containing 0.5% BSA), resuspended in 100  $\mu$ l wash buffer and labelled with mouse anti-human CD44 (R&D Systems) or an isotype control mouse IgG2 for 30 min. After washing, cells were labelled with a rabbit anti-mouse fluorescein isothiocyanate (FITC)-conjugated secondary antibody (Dako) for 30 min. Cells were then washed twice in PBS and resuspended in 300  $\mu$ l PBS for flow cytometric analysis. The level of FITC fluorescence was measured using a FACSCalibur flow cytometer (Becton Dickinson).

Cytochemical assessment of osteoclast formation

Cell preparations on cover-slips at 24 h and 14 days were assessed histochemically for the expression of the osteoclast-associated enzyme, tartrate-resistant acid phosphatase (TRAP). Histochemical staining for TRAP was carried out using a commercially available kit (Sigma, UK). Cell preparations were fixed in citrate/acetone solution and stained for acid phosphatase, using naphthol AS-BI phosphate as a substrate, in the presence of 1.0 M tartrate; the product was reacted with fast garnet GBC salt [30]. Cell preparations on cover-slips were also stained immunohistochemically by an indirect immunoperoxidase technique with the monoclonal antibody 23C6 (Serotec, UK), which is directed against CD51; the vitronectin receptor (VNR), a highly osteoclast-associated antigen [10]; 3G5, a mouse anti-human CD44 (anti-CD44 v3, subclass IgG<sub>2a</sub>) (R&D Systems Europe) expressed by PBMC and osteoclasts; Tuk 4 (Dako, Japan), which is directed against CD14, a monocyte antigen which is not expressed by osteoclasts [5, 20]; and M7254 (Dako, UK), which is directed against CD3, a T-cell marker. The cell preparations on cover-slips were counterstained with haematoxylin. Positive controls for CD14<sup>+</sup> and CD44<sup>+</sup> staining consisted of cell preparations on cover-slips of peripheral blood monocytes and, for VNR staining, osteoclasts from giant cell tumour of the bone. Negative controls consisted of cover-slips with no added primary antibody and isotype control for each antibody (IgG<sub>2</sub> or IgG<sub>1</sub>).

Functional evidence of osteoclast differentiation

Functional evidence of osteoclast differentiation was determined by a lacunar resorption assay system using cell culture on dentine slices [13, 17]. Dentine provides a smooth-surface mineralised substrate for the assessment of lacunar resorption. After cells had been cultured on dentine slices for 24 h and for 3, 7, 10, 14, 18 and 21 days, the slices were removed from the wells, rinsed in PBS and placed in 0.25% trypsin for 15 min. The slices were then washed vigorously in distilled water and left overnight in 1 M ammonium hydroxide. The dentine slices were then sonicated to remove cell debris and stained with 0.5% toluidine blue. Dentine slices were examined by light microscopy and the percentage surface area of lacunar resorption in each dentine slice then measured using Adobe PhotoShop 5.5 image analysis software.

Ultrastructural evidence of osteoclast differentiation

Ultrastructural evidence of osteoclast differentiation was determined by transmission electron microscopy (TEM) and scanning electron microscopy (SEM). SEM was performed after cells had been cultured on dentine slices for 24 h and for 3, 7, 10, 14, 18 and 21 days. The cell cultures on dentine slices were fixed in a 4% glutaraldehyde solution and then dehydrated by passing through graded alcohols and then through graded hexamethyldisilazane solution (Sigma, UK) before being air dried. The dentine slices were then mounted onto aluminium stubs using double-sided Sellotape, sputtered with gold and examined using a Philips SEM 505 scanning electron microscope. TEM was performed after cells had been cultured on dentine slices for 15 days. The cell cultures were fixed with 2.5% glutaraldehyde/0.1 M cacodylate buffer, pH 7.2, postfixed in osmium tetroxide, dehydrated by passing through graded alcohols and then embedded in epoxy resin. Serial thin sections were cut and then stained with uranyl acetate and lead citrate before examination in a Joel 1200EX transmission electron microscope.

The effect of OA, RA and PPA synovial fluid on osteoclast resorption activity

The effect of OA, RA and PPA synovial fluid on osteoclast resorption activity was determined using cultures of mature osteoclasts obtained from two giant cell tumours of bone. Giant cell tumour tissue was curetted with a scalpel blade and the resultant cell suspension added to dentine slices in 96-well tissue culture plates. Cells were settled on the dentine slices for 2 h, washed in MEM, and then placed in 24-well tissue culture plates containing 1 ml MEM/FCS and 10% RA, PPA or OA synovial fluid. Cell cultures were incubated for 24 h, after which time the extent of lacunar resorption was assessed as described above.

#### Enzyme-linked immunosorbent assay for OPG/TNF $\alpha$

Aliquots of synovial fluid were assayed to determine the concentration of OPG and TNF $\alpha$  by an enzyme-linked immunosorbent assay (ELISA) system (Duoset; R&D Systems). The 96-well plates were coated with 2 µg/ml mouse monoclonal anti-human OPG or with mouse monoclonal anti-human TNF $\alpha$  (R&D Systems). The OPG standard curve was generated using recombinant human OPG (R&D Systems) at concentrations from 2,000 to 31.25 pg/ml, and the TNF $\alpha$  standard curve was generated using recombinant human TNF $\alpha$  from 1,000 to 15.65 pg/ml (R&D Systems). The secondary antibodies were biotinylated anti-human OPG and anti-human TNFa (R&D Systems) at 200 ng/ml, and detection was done using streptavidin-horseradish peroxidase (R&D Systems). The reaction was stopped after 30 min of incubation in the dark by addition of 50  $\mu$ l 2 M H<sub>2</sub>SO<sub>4</sub>. The plate was read at 450 nm on a Dynatech plate reader using Revelation software.

#### Statistical analysis

Each experiment was carried out in triplicate. Data are presented as the mean percentage lacunar resorption +/- standard error of the mean. Statistical analysis on measurements of mean percentage area resorbed was performed using Student's *t* test. Values less than *p*=0.05 were considered significant.

#### **Results**

#### Phenotypic characteristics of isolated PBMCs

Isolated PBMCs incubated for 24 h on glass cover-slips, in the presence or absence of synovial fluid, expressed the monocyte/macrophage marker CD14 and were negative for CD3 and the osteoclast markers TRAP and VNR. Twentyfour-hour PBMC cultures on dentine slices showed no evidence of lacunar resorption. Isolated cells thus expressed the cytochemical and functional phenotype of monocytes and not osteoclasts. Flow cytometry and immunohistochemistry showed that isolated PBMCs incubated for 24 and 72 h on glass cover-slips in the presence of M-CSF and RANKL also expressed CD44, an antigen which is associated with substrate adhesion and cell-cell fusion (Fig. 2).

### The effect of inflammatory (RA, PPA) and noninflammatory (OA) synovial fluid on osteoclast formation

In control cultures, PBMCs were incubated for up to 21 days with 10% FBS in the presence of M-CSF and RANKL. Under these conditions, numerous TRAP<sup>+</sup> and VNR<sup>+</sup> multinucleated cells were seen in 14-day cultures on cover-slips, and numerous resorption pits were formed in 21-day cultures on dentine slices. Substitution of RA, PPA or OA synovial fluid for either M-CSF or RANKL in these monocyte cultures did not result in the formation of TRAP<sup>+</sup>/VNR<sup>+</sup> cells.

PBMCs incubated for up to 21 days with 10% RA, PPA or OA synovial fluid, in the presence of M-CSF and RANKL, also showed formation of  $TRAP^+$  and  $VNR^+$  cells and evidence of lacunar resorption (Figs. 3, 4 and 5a). In contrast to PBMC cultures incubated in the absence of synovial fluid, where  $TRAP^+$  and  $VNR^+$  cells first appeared after 5 and 7 days of incubation, respectively,  $TRAP^+$  and  $VNR^+$  mononuclear and multinucleated cells

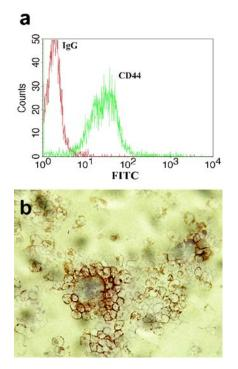

Fig. 2 Seventy-two-hour PBMC cultures incubated with M-CSF and RANKL, analysed for CD44 expression by **a** flow cytometry utilizing antibodies directed against CD44 and its isotype IgG2 and by **b** immunohistochemistry showing expression of the CD44 receptor on mononuclear cells. Original magnification  $\times$ 400 immunoperoxidase

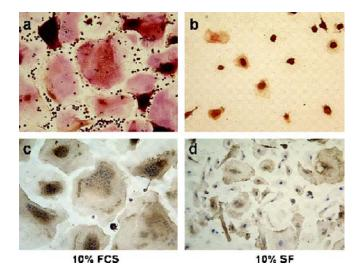

**Fig. 3** Fourteen-day PBMC cultures incubated with M-CSF and RANKL, showing **a** large multinucleated TRAP<sup>+</sup> cells in control cultures and **b** numerous small largely mononuclear TRAP<sup>+</sup> cells, in the presence of 10% RA synovial fluid, and **c** large multinucleated VNR<sup>+</sup> cells in control cultures and **d** small multinucleated mononuclear VNR<sup>+</sup> cells, in the presence of 10% RA synovial fluid. Original magnification ×200

were seen as early as 3 days after PBMC cultures containing 10% OA, RA or PPA synovial fluid were commenced.

More TRAP<sup>+</sup> and VNR<sup>+</sup> cells were formed in PBMC cultures to which RA and PPA synovial fluids were added. The majority of TRAP<sup>+</sup> and VNR<sup>+</sup> cells present in synovial-fluid-treated cultures appeared mononuclear. Few large TRAP<sup>+</sup> and VNR<sup>+</sup> multinucleated cells were formed in PBMC cultures containing synovial fluid, most multinucleated cells being relatively small and containing less than four nuclei. A significant increase in the number of VNR<sup>+</sup> cells was noted in PBMC cultures treated with 10% RA and PPA compared to OA synovial fluid (Fig. 4). The latter was not significantly different from control cultures to which FBS was added. TEM examination of the mononuclear cells formed in PBMC cultures on dentine slices in 10% RA synovial fluid showed that actively

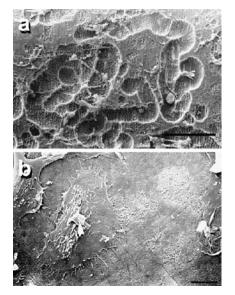

Fig. 5 SEM photomicrograph of an 18-day PBMC culture on a dentine slice incubated with M-CSF, RANKL and 10% RA synovial fluid showing **a** low- and **b** high-power views of lacunar resorption and **c** low-grade surface resorption. Size bar=10  $\mu$ m

resorbing mononuclear cells had a well-developed ruffled border, a characteristic ultrastructural feature of osteoclasts (Fig. 6).

The effect of inflammatory (RA, PPA) and non-inflammatory (OA) synovial fluid on lacunar resorption.

In PBMC control cultures, lacunar resorption on dentine slices was first detected on day 14 of culture (Fig. 5a). However, in PBMC cultures to which OA, RA or PPA synovial fluid was added, resorption began between the seventh and tenth day of incubation. Extensive resorption pit formation was noted in PBMC cultures to which RA and PPA synovial fluids were added; this increased resorption was significant both relative to control PBMC

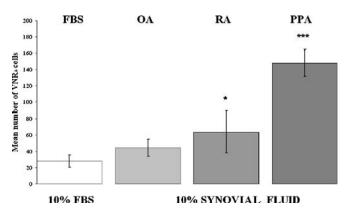

**Fig. 4** Mean number of VNR<sup>+</sup> cells formed in 14-day PBMC cultures incubated with M-CSF and RANKL in the presence of 10% FBS (control) and 10% OA, RA and PPA synovial fluid. \*p<0.005 and \*\*\*p<0.0001 relative to control

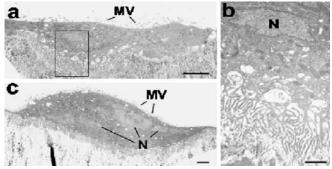

Fig. 6 TEM photomicrograph of an 18-day PBMC culture on a dentine slice incubated with M-CSF, RANKL and 10% RA synovial fluid showing **a** mononuclear cell with a ruffled border [shown in (**b**) at high power] actively resorbing bone and **c** multinucleated cell resorbing bone. *N* nucleus, *MV* microvilli. In (**a**) and (**c**), size bar=10  $\mu$ m, and in (**b**), the size bar=2  $\mu$ m

cultures and to cultures containing OA synovial fluid (p=0.03 and p=0.02, respectively) (Fig. 7). Although most resorption seen in the cultures was lacunar in type, a form of non-lacunar resorption characterised by superficial roughening of the dentine surface was also noted both around resorption pits and in direct relation to cells on the bone surface (Fig. 5b). PBMC cultures to which 10% OA synovial fluid had been added showed a similar level of resorption to that seen in control cultures. The addition of synovial fluid from OA, RA and PPA joints had no significant difference on the extent of lacunar resorption by mature osteoclasts isolated from giant cell tumour of bone (Fig. 8); this finding suggests that the increased resorption seen in cultures treated with RA and PPA synovial fluid was due to increased osteoclast formation rather than increased osteoclast resorption activity.

# TNF $\alpha$ and OPG concentration in OA, RA and PPA synovial fluids

Although there was some variation in the concentration of TNF $\alpha$  in the synovial fluid samples taken from individual RA (5.7–20 pg/ml) and PPA (4.7–8.2 pg/ml) joints, the concentration of TNF $\alpha$  in RA and PPA joint synovial fluid was higher than that seen in OA joint fluid, where the TNF $\alpha$  concentration was much less variable (4.3–5.5 pg/ml). Osteoclast formation and lacunar resorption were most pronounced in PBMC cultures to which RA and PPA synovial fluids containing the highest levels of TNF $\alpha$  were added. Only small variations in the concentration of OPG were observed in OA, RA and PPA joints, all fluids tested exhibiting OPG concentrations below 3.5 pg/ml.

## Discussion

Mononuclear osteoclast precursors are present in the synovial macrophage population of RA and OA joints, and osteoclast formation by these cells occurs in the presence of M-CSF and RANKL [13, 17]. Variations in the

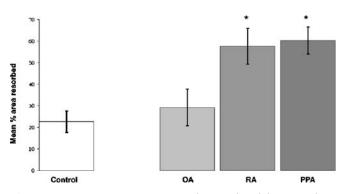

Fig. 7 Mean percentage area resorption produced by osteoclasts formed in PBMC cultures incubated with M-CSF and RANKL in the presence of 10% non-inflammatory (OA) and inflammatory (RA/PPA) synovial fluid. \*p<0.05 relative to 10% OA synovial fluid

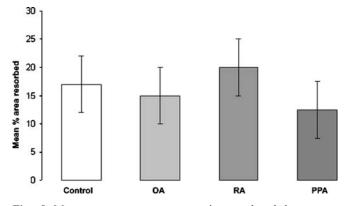

Fig. 8 Mean percentage area resorption produced by mature osteoclasts isolated from giant cell cultures incubated in the presence of 10% non-inflammatory (OA) and inflammatory (RA/ PPA) synovial fluid

cellular and humoral composition of synovial fluid reflect changes in the synovial tissues with which the fluid is in continuity. Normal synovial fluid is a dialysate of plasma, containing hyaluronan, glycoproteins, albumin and small quantities of larger proteins decreasing in amount with an increase in molecular size. In inflammatory synovial fluid, increasing amounts of all proteins, including high molecular weight proteins found in the plasma, enter the joint. These factors may significantly influence cell differentiation and function, as may cytokines and growth factors produced by activated fibroblasts and leucocytes found in inflamed synovial tissue. RA synovium contains a significant macrophage infiltrate; this is reflected in the high number of macrophages found in the synovial fluid of inflamed RA joints. The extent of synovial macrophage infiltration correlates strongly with the degree of joint erosion in arthritis [42], and increased osteoclast formation has been noted in cultures of synovial macrophages from RA compared with OA joints [17].

In the present study, we have shown that the synovial fluid derived from inflamed (RA/crystal arthropathy) joints stimulates RANKL-induced macrophage-osteoclast differentiation. We found that the addition of synovial fluid to monocyte cultures incubated with RANKL and M-CSF resulted in the formation of mononuclear cells and small multinucleated cells that expressed TRAP and VNR, markers of the osteoclast phenotype; these cells possessed a ruffled border and fulfilled the essential functional criterion of osteoclasts, being capable of lacunar resorption. We also found that inflammatory synovial fluid from RA and PPA joints markedly stimulated osteoclast formation and lacunar resorption. In the presence of noninflammatory OA synovial fluid, osteoclast formation and lacunar resorption were similar to that seen in control cultures, but in the presence of RA and PPA synovial fluid, there was a twofold increase in lacunar resorption relative to OA and control cultures.

In the presence of 10% synovial fluid, many of the  $TRAP^+/VNR^+$  cells in monocyte cultures were either mononuclear or contained fewer than four nuclei. These

cells exhibited cytochemical, functional and ultrastructural characteristics of osteoclasts, being TRAP<sup>+</sup>/VNR<sup>+</sup> and capable of lacunar resorption pit formation; these cells also had a ruffled border, an area of membrane specialisation which is essential for bone resorption. Mononuclear cells that express the cytochemical and functional characteristics of osteoclasts have previously been noted in cultures of marrow cells and tissue macrophages [6, 7, 34]. Our findings are similar to those of a recent study which found that a significant proportion of bone-resorbing osteoclasts that form in cultures of synovial fluid macrophages are small and contain fewer than four nuclei [1]. The reason for the limited capacity mononuclear phagocytes incubated in synovial fluid to form polykaryons is not known, but it may be related to the fact that synovial fluid contains abundant hyaluronic acid. The CD44 receptor, which we have shown in this study to be expressed by monocytes, is indispensable for cell fusion, and fusion of mononuclear phagocytes is associated with osteoclast differentiation [41]. Since CD44 is the principal receptor for hyaluronic acid [3], it is possible that occupancy of the CD44 receptor by hyaluronic acid and its breakdown products results in a limited capacity of this macrophage population to carry out cell fusion. Occupancy of the CD44 receptor by hyaluronic acid and CD44 antibodies has been reported to inhibit cell fusion without altering osteoclast resorption activity [19, 39].

There was an increase in the number of bone-resorbing cells formed in monocyte cultures to which inflammatory (RA and PPA) synovial fluids were added compared with OA synovial fluid. Although most of the resorption carried out by these cells was lacunar in type, many of the cells exhibited a form of low-grade (non-lacunar) resorption of the dentine surface. This type of resorption has previously been described in arthroplasty-derived and tumour-derived macrophage cultures [18, 35]; however, the extent of the low-grade resorption seen in the monocyte cultures treated with inflammatory synovial fluid was much more extensive than in previous studies, and it is possible that the mononuclear and small multinucleated osteoclastic cells that form in cultures treated with RA and PPA synovial fluid exhibit an increased capacity for this type of resorption.

The resorption activity of mature osteoclasts was not stimulated when inflammatory synovial fluid was added to cultures of osteoclasts derived from giant cell tumours of bone. This suggests that the increased resorption that followed the addition of inflammatory synovial fluid occurred through stimulation of osteoclast formation rather than mature osteoclast activity. Pigmented villonodular synovitis (PVNS) is a condition in which there is periatricular bone resorption associated with heavy macrophage and giant cell infiltrate in synovial tissues. The giant cells in PVNS exhibit the phenotypic characteristics of mature osteoclasts [9, 31]. These osteoclast-like giant cells are most likely formed from synovial macrophages, and stimulation of osteoclast formation under this condition may be similarly promoted by a factor present in PVNS synovial fluid, which is known to contain giant cells.

Levels of RANKL are known to be increased in RA compared with OA synovial fluid [22], but it is unlikely that RANKL alone represents the pro-osteoclastogenic factor in inflammatory synovial fluid because osteoclast formation did not occur when inflammatory synovial fluid was added to monocyte cultures (in the presence of M-CSF). Likewise, although M-CSF has been reported to be increased in RA synovial fluid [38], M-CSF is unlikely to be the factor promoting osteoclast formation in inflammatory synovial fluid because the addition of inflammatory synovial fluid to monocyte cultures (in the presence of RANKL) did not stimulate osteoclast formation and resorption. It has been noted that the level of OPG in synovial fluid is decreased in RA compared with OA joints [22]. We measured the concentration of OPG by ELISA and found in our samples that it was not significantly different in OA, RA and PPA joint fluids. RANKL, however, is known to exist in a soluble form, and it remains possible that the RANKL to OPG ratio could be increased by stimulation of RANKL production by fibroblasts and activated T and B lymphocytes, all of which have been shown to support osteoclast formation in RA [36, 40].

The synovial membrane and synovial fluid in RA and crystal arthritis are known to contain large amounts of TNF $\alpha$  [28, 32], and TNF $\alpha$  has been reported to stimulate RANKL-induced osteoclastogenesis by modulating stromal cell expression of RANKL and OPG [15, 16]. Osteoclast differentiation, however, could not have been stimulated by stromal cells in inflammatory synovial fluid because our cultures contained only monocytes. Recent studies have shown that  $TNF\alpha$  can stimulate osteoclast formation from marrow precursors in the presence of permissive levels of RANKL [27], and it is possible that the high levels of TNF $\alpha$  in inflammatory synovial fluid could have stimulated osteoclast formation in this way. Another means whereby  $TNF\alpha$  in inflammatory synovial fluid could have stimulated osteoclast formation is through a RANKL-independent mechanism. We and others have shown that TNF $\alpha$  (in the presence of M-CSF) can induce osteoclast formation from mouse marrow precursors and human monocytes and macrophages [8, 21, 24]. We have also recently shown that  $TNF\alpha$  can induce osteoclast formation from synovial fluid macrophages isolated from RA and PPA joints [1]. Whether TNF $\alpha$  alone or in concert with other growth factors and cytokines stimulates osteoclast formation by RANKL-dependent and/or RANKLindependent mechanism in inflammatory arthritis is not certain, but a role for TNF  $\alpha$  is suggested by our finding that the most extensive resorption was seen in the monocyte cultures to which RA and PPA inflammatory synovial fluids containing the highest levels of  $TNF\alpha$  were added.

Acknowledgements This study was approved by the Oxford Research Ethics Committee. The authors wish to thank all the volunteers who kindly donated blood samples for this study. We also extend our thanks to Dr. David Lacey, Amgen Inc., for providing the soluble RANKL. This work was funded by Action Research and the Frances and Augustus Newman Foundation. I.A. is the recipient of a Research into Ageing DPhil studentship.

#### References

- Adamopoulos IE, Sabokbar A, Wordsworth BP, Carr A, Ferguson DJ, Athanasou NA (2006) Synovial fluid macrophages are capable of osteoclast formation and resorption. J Pathol 208:35–43
- Arnett FC, Edworthy SM, Bloch DA, McShane DJ, Fries JF, Cooper NS, Healey LA, Kaplan SR, Liang MH, Luthra HS et al (1998) The American Rheumatism Association 1987 revised criteria for the classification of rheumatoid arthritis. Arthritis Rheum 31:315–24
- Aruffo A, Stamenkovic I, Melnick M, Underhill CB, Seed B (1990) CD44 is the principal cell surface receptor for hyaluronate. Cell 61:1303–13
- Athanasou NA (1996) Cellular biology of bone-resorbing cells. J Bone Joint Surg Am 78:1096–112
- Athanasou NA, Quinn J (1990) Immunophenotypic differences between osteoclasts and macrophage polykaryons: immunohistological distinction and implications for osteoclast ontogeny and function. J Clin Pathol 43:997–1003
- Athanasou NA, Quinn J, Ferguson DJ, McGee JO (1991) Bone resorption by macrophage polykaryons of giant cell tumour of tendon sheath. Br J Cancer 63:527–533
- Athanasou NA, Quinn J, Bulstrode CJ (1992) Resorption of bone by inflammatory cells derived from the joint capsule of hip arthroplasties. J Bone Joint Surg Br 74:57–62
- Azuma Y, Kaji K, Katogi R, Takeshita S, Kudo A (2000) Tumor necrosis factor-alpha induces differentiation of and bone resorption by osteoclasts. J Biol Chem 275:4858–4864
- Darling JM, Goldring SR, Harada Y, Handel ML, Glowacki J, Gravallese EM (1997) Multinucleated cells in pigmented villonodular synovitis and giant cell tumor of tendon sheath express features of osteoclasts. Am J Pathol 150:1383–1393
- Davies J, Warwick J, Totty N, Philp R, Helfrich M, Horton M (1989) The osteoclast functional antigen, implicated in the regulation of bone resorption, is biochemically related to the vitronectin receptor. J Cell Biol 109:1817–1826
- Feldmann M, Brennan FM, Maini RN (1996) Role of cytokines in rheumatoid arthritis. Annu Rev Immunol 14:397–440
- 12. Freemont A, Denton J (1991) Atlas of synovial fluid cytopathology. Kluwer Academic Publishers, Boston
- Fujikawa Y, Quinn JM, Sabokbar A, McGee JO, Athanasou NA (1996) The human osteoclast precursor circulates in the monocyte fraction. Endocrinology 137:4058–4060
- 14. Fujikawa Y, Sabokbar A, Neale S, Athanasou NA (1996) Human osteoclast formation and bone resorption by monocytes and synovial macrophages in rheumatoid arthritis. Ann Rheum Dis 55:816–822
- Hofbauer LC, Lacey DL, Dunstan CR, Spelsberg TC, Riggs BL, Khosla S (1999) Interleukin-1beta and tumor necrosis factor-alpha, but not interleukin-6, stimulate osteoprotegerin ligand gene expression in human osteoblastic cells. Bone 25:255–259
- Hofbauer LC, Khosla S, Dunstan CR, Lacey DL, Boyle WJ, Riggs BL (2000) The roles of osteoprotegerin and osteoprotegerin ligand in the paracrine regulation of bone resorption. J Bone Miner Res 15:2–12
- Itonaga I, Fujikawa Y, Sabokbar A, Murray DW, Athanasou NA (2000) Rheumatoid arthritis synovial macrophage–osteoclast differentiation is osteoprotegerin ligand-dependent. J Pathol 192:97–104
- Itonaga I, Schulze E, Burge PD, Gibbons CL, Ferguson D, Athanasou NA (2002) Phenotypic characterization of mononuclear and multinucleated cells of giant cell reparative granuloma of small bones. J Pathol 198:30–36
- Kania JR, Kehat-Stadler T, Kupfer SR (1997) CD44 antibodies inhibit osteoclast formation. J Bone Miner Res 12:1155–1164
- Knapp W, Dorken B, Gilks WR, Rieber EP, Schmidt RE, Stein H, von dem Borne AEGK (1989) Leukocyte typing IV: white cell differentiation antigen. Oxford University Press, New York

- 21. Kobayashi K, Takahashi N, Jimi E, Udagawa N, Takami M, Kotake S, Nakagawa N, Kinosaki M, Yamaguchi K, Shima N, Yasuda H, Morinaga T, Higashio K, Martin TJ, Suda T (2000) Tumor necrosis factor {alpha} stimulates osteoclast differentiation by a mechanism independent of the ODF/RANKL-RANK interaction. J Exp Med 191:275–286
- 22. Kotake S, Udagawa N, Hakoda M, Mogi M, Yano K, Tsuda E, Takahashi K, Furuya T, Ishiyama S, Kim KJ, Saito S, Nishikawa T, Takahashi N, Togari A, Tomatsu T, Suda T, Kamatani N (2001) Activated human T cells directly induce osteoclastogenesis from human monocytes: possible role of T cells in bone destruction in rheumatoid arthritis patients. Arthritis Rheum 44:1003–1012
- Krenn V, Morawietz L, Haupl T, Neidel J, Petersen I, Konig A (2002) Grading of chronic synovitis—a histopathological grading system for molecular and diagnostic pathology. Pathol Res Pract 198(5):317–325
- 24. Kudo O, Fujikawa Y, Itonaga I, Sabokbar A, Torisu T, Athanasou NA (2002) Proinflammatory cytokine (TNFalpha/ IL-1alpha) induction of human osteoclast formation. J Pathol 198:220–227
- 25. Kudo O, Sabokbar A, Pocock A, Itonaga I, Fujikawa Y, Athanasou NA (2003) Interleukin-6 and interleukin-11 support human osteoclast formation by a RANKL-independent mechanism. Bone 32:1–7
- 26. Lacey DL, Timms E, Tan HL, Kelley MJ, Dunstan CR, Burgess T, Elliott R, Colombero A, Elliott G, Scully S, Hsu H, Sullivan J, Hawkins N, Davy E, Capparelli C, Eli A, Qian YX, Kaufman S, Sarosi I, Shalhoub V, Senaldi G, Guo J, Delaney J, Boyle WJ (1998) Osteoprotegerin ligand is a cytokine that regulates osteoclast differentiation and activation. Cell 93:165–176
- 27. Lam J, Takeshita S, Barker JE, Kanagawa O, Ross FP, Teitelbaum SL (2000) TNF-[alpha] induces osteoclastogenesis by direct stimulation of macrophages exposed to permissive levels of RANK ligand. J Clin Invest 106:1481–1488
- Lettesjo H, Nordstrom E, Strom H, Nilsson B, Glinghammar B, Dahlstedt L, Moller E (1998) Synovial fluid cytokines in patients with rheumatoid arthritis or other arthritic lesions. Scand J Immunol 48:286–292
- McCarty D (1993) Synovial fluid. In: McCarty D, Koopman WJ (eds) Arthritis and allied conditions. Lea & Febiger, Philadelphia
- Minkin C (1982) Bone acid phosphatase: tartrate-resistant acid phosphatase as a marker of osteoclast function. Calcif Tissue Int 34:285–290
- Neale SD, Kristelly R, Gundle R, Quinn JM, Athanasou NA (1997) Giant cells in pigmented villo nodular synovitis express an osteoclast phenotype. J Clin Pathol 50:605–608
- 32. Partsch G, Steiner G, Leeb BF, Dunky A, Broll H, Smolen JS (1997) Highly increased levels of tumor necrosis factor-alpha and other proinflammatory cytokines in psoriatic arthritis synovial fluid. J Rheumatol 24:518–523
- 33. Quinn JM, Elliott J, Gillespie MT, Martin TJ (1998) A combination of osteoclast differentiation factor and macrophage-colony stimulating factor is sufficient for both human and mouse osteoclast formation in vitro. Endocrinology 139:4424–4427
- Quinn JM, Whitty GA, Byrne RJ, Gillespie MT, Hamilton JA (2002) The generation of highly enriched osteoclast-lineage cell populations. Bone 30:164–170
- 35. Sabokbar A, Fujikawa Y, Neale S, Murray DW, Athanasou NA (1997) Human arthroplasty derived macrophages differentiate into osteoclastic bone resorbing cells. Ann Rheum Dis 56: 414–420
- 36. Shigeyama Y, Pap T, Kunzler P, Simmen BR, Gay RE, Gay S (2000) Expression of osteoclast differentiation factor in rheumatoid arthritis. Arthritis Rheum 43:2523–2530

- 37. Simonet WS, Lacey DL, Dunstan CR, Kelley M, Chang MS, Luthy R, Nguyen HQ, Wooden S, Bennett L, Boone T, Shimamoto G, DeRose M, Elliott R, Colombero A, Tan HL, Trail G, Sullivan J, Davy E, Bucay N, Renshaw-Gegg L, Hughes TM, Hill D, Pattison W, Campbell P, Boyle WJ et al (1997) Osteoprotegerin: a novel secreted protein involved in the regulation of bone density. Cell 89:309–319
- Smith JB, Bocchieri MH, Smith JB Jr, Sherbin-Allen L, Abruzzo JL (1990) Colony stimulating factor occurs in both inflammatory and noninflammatory synovial fluids. Rheumatol Int 10:131–134
- Sterling H, Saginario C, Vignery A (1998) CD44 occupancy prevents macrophage multinucleation. J Cell Biol 143:837–847
- 40. Takayanagi H, Iizuka H, Juji T, Nakagawa T, Yamamoto A, Miyazaki T, Koshihara Y, Oda H, Nakamura K, Tanaka S (2000) Involvement of receptor activator of nuclear factor kappaB ligand/osteoclast differentiation factor in osteoclastogenesis from synoviocytes in rheumatoid arthritis. Arthritis Rheum 43:259–269
- Vignery A (2000) Osteoclasts and giant cells: macrophagemacrophage fusion mechanism. Int J Exp Pathol 81:291–304
- 42. Yanni G, Whelan A, Feighery C, Bresnihan B (1994) Synovial tissue macrophages and joint erosion in rheumatoid arthritis. Ann Rheum Dis 53:39–44